

United Healthcare[®] Community Plan

UnitedHealthcare[®] Community Plan <u>Medical Policy</u>

Brow Ptosis and Eyelid Repair (for Louisiana Only)

Policy Number: CS008LA.QR Effective Date: January 1, 2023 TBD

| Instructions | for | Use |
|--------------|-----|-----|
|--------------|-----|-----|

| Table of Contents | Page |
|-------------------------------------|------|
| Application | 1 |
| Coverage Rationale | 1 |
| Definitions | 3 |
| Applicable Codes | 4 |
| Clinical Evidence | 6 |
| U.S. Food and Drug Administration | 9 |
| References | 10 |
| Policy History/Revision Information | 10 |
| Instructions for Use | 12 |

Application

This Medical Policy only applies to the state of Louisiana.

Coverage Rationale

Note: The InterQual[®] criteria below only applies to persons 18 years of age and older.

Brow ptosis repair and repair of the eyelid are considered <u>reconstructive</u> and medically necessary in certain circumstances. For medical necessity clinical coverage criteria, refer to the InterQual[®] CP: Procedures:

- Blepharoplasty
- Ectropion Repair
- Entropion Repair
- Eyelid Lesion Excision, +/- Reconstruction
- Eyelid Reconstruction
- Ptosis Repair

Click <u>here</u> to view the InterQual® criteria.

Browpexy or Internal browlift are not considered reconstructive and are not medically necessary as they do not correct a functional impairment.

Note: If multiple procedures are requested, criteria for each individual procedure must be met.

Browpexy or Internal browlift are not considered reconstructive and are not medically necessary as they do not correct a Functional Impairment.

Eyelid surgery for correction of lagophthalmos is considered reconstructive and medically necessary when the upper eyelid is not providing complete closure to the eye, resulting in dryness and other complications.

Lid retraction surgery (CPT 67911) is considered reconstructive and medically necessary when all of the following criteria are present:

- Other causes have been eliminated as the reason for the lid retraction such as use of dilating eye drops, glaucoma medications; and
- Clear, high-quality, clinical photographs document the pathology; and
- There is Functional Impairment (such as 'dry eyes', pain/discomfort, tearing, blurred vision); and
- Tried and failed conservative treatments; and
- In cases of thyroid eye disease two or more Hertel measurements at least 6 months apart with the same base measurements are unchanged

Canthoplasty/canthopexy (CPT 21280, 21282, 67950) is considered reconstructive and medically necessary when all of the following criteria are present:

- Functional Impairment; and
- Clear, high-quality, clinical photographs document the pathology; and
- Repair of ectropion or entropion will not correct condition; and
- At least one of the following is present:
- o Epiphora (excess tearing) not resolved by conservative measures; or
 - o Corneal dryness unresponsive to lubricants; or
 - o Corneal ulcer

Repair of Floppy Eyelid Syndrome (FES) (CPT 67961 and 67966) is considered reconstructive and medically necessary when all of the following are present and have been documented and confirmed by history and examination:

- Subjective symptoms must include eyelids spontaneously "flipping over" when the member sleeps due to rubbing on the pillow, and one of the following:
 - Eye pain or discomfort; or
 - Excess tearing; or
 - Eye irritation, ocular redness and discharge.
- Physical examination that documents all of the following:
 - O Both of the following:
 - Eyelash ptosis; and
 - Significant upper eyelid laxity; and
 - One of the following:
 - Presence of giant papillary conjunctivitis (GPC);
 - or
 - Corneal findings such as one of the following:
 - Superficial punctate erosions (SPK); or
 - <u>Corneal abrasion (documentation of a history of corneal abrasion or recurrent</u> erosion syndrome is considered sufficient); or
 - Microbial keratitis

• Clear, high-quality, clinical photographs that clearly document Floppy Eyelid Syndrome and demonstrate both of the following:

- O Lids must be everted in the photographs; and
- Conjunctival surface (underbelly) of the lids must be clearly visible

- Documentation that conservative treatment has been tried and failed. Examples may include:
 - Ocular lubricants both drops (daytime) and ointments (bedtime); or
 - O Short trial of antihistamines; or
 - o Topical steroid drops; or
 - o Eye shield and/or taping the lids at bedtime
 - Other causes of the eye findings have been ruled out. Examples may include:
 - O Allergic conjunctivitis
 - Atopic keratoconjunctivitis
 - **<u>o</u> Blepharitis**
 - O Contact lens (CL) complication
 - O Dermatochalasis
 - <u>o Ectropion</u>
 - O GPC that is not related to FES
 - O Ptosis of the lid(s)
 - Superior limbic keratoconjunctivitis (SLK)

Definitions

The following Check the definitions may not apply to all plans. Refer to the member specific benefit plan document for applicable within the federal, state, and contractual requirements that supersede the definitions below.

Congenital Anomaly: A physical developmental defect that is present at the time of birth, and that is identified within the first twelve months of birth.

Cosmetic Procedures: Procedures or services that change or improve appearance without significantly improving physiological function.

Floppy Eyelid Syndrome (FES): Characterized by significant upper eyelid laxity and chronic papillary conjunctivitis in upper palpebral conjunctiva that is poorly responsive to topical lubrication and steroids. FES is known to be associated with obesity, obstructive sleep apnea, Down syndrome, and keratoconus. Keratoconus can be linked to frequent rubbing and mechanical effect on the palpebral conjunctiva and cornea.

Functional or Physical or Physiological Impairment: A Functional or Physical or Physiological Impairment causes deviation from the normal function of a tissue or organ. This results in a significantly limited, impaired, or delayed capacity to move, coordinate actions, or perform physical activities and is exhibited by difficulties in one or more of the following areas: physical and motor tasks; independent movement; performing basic life functions.

Marginal Reflex Distance -1 (MRD-1): Measures the number of millimeters from the corneal light reflex or center of the pupil to the upper lid margin. (Note: The "-1" in MRD-1 refers to the upper lid and not the measurement in millimeters.) (Nerad, 2021).

Reconstructive Procedures: Reconstructive Procedures when the primary purpose of the procedure is either of the following:

- Treatment of a medical condition.
- Improvement or restoration of physiologic function.

Brow Ptosis and Eyelid Repair (for Louisiana Only)Page 3 of 12UnitedHealthcare Community Plan Medical PolicyEffective TBDProprietary Information of UnitedHealthcare. Copyright 2023 United HealthCare Services, Inc.

Reconstructive Procedures include surgery or other procedures which are related to an Injury, Sickness or Congenital Anomaly. The primary result of the procedure is not a changed or improved physical appearance.

Procedures that correct an anatomical Congenital Anomaly without improving or restoring physiologic function are considered Cosmetic Procedures. The fact that you may suffer psychological consequences or socially avoidant behavior as a result of an Injury, Sickness or Congenital Anomaly does not classify surgery (or other procedures done to relieve such consequences or behavior) as a **Reconstructive Procedure**. reconstructive procedure.

Visual Field Testing: Visual field measurements with the eyelid skin or ptotic eyebrow in resting position can be used to demonstrate a field defect that improves when the eyebrow and skin fold are lifted (Nerad, 2021).

Applicable Codes

The following list(s) of procedure and/or diagnosis codes is provided for reference purposes only and may not be all inclusive. Listing of a code in this policy does not imply that the service described by the code is a covered or non-covered health service. Benefit coverage for health services is determined by federal, state, or contractual requirements and applicable laws that may require coverage for a specific service. The inclusion of a code does not imply any right to reimbursement or guarantee claim payment. Other Policies and Guidelines may apply.

Note: The following codes may be cosmetic; review is required to determine if considered cosmetic or reconstructive.

| CPT Code | Description |
|---------------|--|
| Blepharoplast | y (Lower Eyelid) |
| 15820 | Blepharoplasty, lower eyelid |
| 15821 | Blepharoplasty, lower eyelid; with extensive herniated fat pad |
| Blepharoplast | y (Upper Eyelid) |
| 15822 | Blepharoplasty, upper eyelid <u>;</u> |
| 15823 | Blepharoplasty, upper eyelid; with excessive skin weighting down lid |
| Brow Ptosis R | epair |
| 67900 | Repair of brow ptosis (supraciliary, mid-forehead or coronal approach) |
| Upper Eyelid | Blepharoptosis Repair |
| 67901 | Repair of blepharoptosis; frontalis muscle technique with suture or other material (e.g., banked fascia) |
| 67902 | Repair of blepharoptosis; frontalis muscle technique with autologous fascial sling (includes obtaining fascia) |
| 67903 | Repair of blepharoptosis; (tarso) levator resection or advancement, internal approach |
| 67904 | Repair of blepharoptosis; (tarso) levator resection or advancement, external approach |
| 67906 | Repair of blepharoptosis; superior rectus technique with fascial sling (includes obtaining fascia) |

Brow Ptosis and Eyelid Repair (for Louisiana Only) UnitedHealthcare Community Plan Medical Policy Proprietary Information of UnitedHealthcare. Copyright 2023 United HealthCare Services, Inc.

| CPT Code | Description |
|--------------------|--|
| 67908 | Repair of blepharoptosis; conjunctivo-tarsoMuller's muscle-levator resection (e.g., Fasanella-Servat type) |
| 67909 | Reduction of overcorrection of ptosis |
| Lid Retractio | n |
| 67911 | Correction of lid retraction |
| Lagophthalmos | |
| 67912 | Correction of lagophthalmos, with implantation of upper eyelid lid load (<u>e.g., eg,</u> gold weight) |
| Ectropion | |
| 67914 | Repair of ectropion; suture |
| 67915 | Repair of ectropion; thermocauterization |
| 67916 | Repair of ectropion; excision tarsal wedge |
| 67917 | Repair of ectropion; extensive (e.g., tarsal strip operations) |
| Entropion | |
| 67921 | Repair of entropion; suture |
| 67922 | Repair of entropion; thermocauterization |
| 67923 | Repair of entropion; excision tarsal wedge |
| 67924 | Repair of entropion; extensive (e.g., tarsal strip or capsulopalpebral fascia repairs operation) |
| Canthus Repai | r and Lid Repair |
| <u>*</u> *21280 | Medial canthopexy (separate procedure) |
| 21282 | Lateral canthopexy |
| Canthus Repai | r and Lid Repair |
| 67950 | Canthoplasty (reconstruction of canthus) |
| 67961 | Excision and repair of eyelid, involving lid margin, tarsus, conjunctiva canthus, or full thickness, may include preparation for skin graft or pedicle flap with adjacent tissue transfer or rearrangement; up to one- fourth of lid margin |
| 67966 | Excision and repair of eyelid, involving lid margin, tarsus, conjunctiva canthus, or full thickness, may include preparation for skin graft or pedicle flap with adjacent tissue transfer or rearrangement; over one- fourth of lid margin |
| Floppy Eyelid | Syndrome |
| <u>67961</u> | Excision and repair of eyelid, involving lid margin, tarsus, conjunctiva canthus, or full thickness, may include preparation for skin graft or pedicle flap with adjacent tissue transfer or rearrangement; up to one- fourth of lid margin |
| <u>67966</u> | Excision and repair of eyelid, involving lid margin, tarsus, conjunctiva canthus, or full thickness, may include preparation for skin graft or pedicle flap with adjacent tissue transfer or rearrangement; over one- fourth of lid margin |

 $\ensuremath{\textit{CPT}}^{\ensuremath{\texttt{0}}}$ is a registered trademark of the American Medical Association

Codes labeled with an asterisk (*) are not on the state of Louisiana Fee Schedule and therefore not covered by the State of Louisiana Medicaid Program.

Clinical Evidence

Browpexy/Internal BrowLiftBrowlift

Korn et al (2016) cited that an internal browpexy will not elevate a severely ptotic brow and in general should only be considered when minimal brow ptosis is present or if stabilization and prevention of descent of the eyebrow is desired. The author noted that the principle disadvantage of an internal browpexy is the limited effect and questionable longevity.

Floppy Eyelid Syndrome (FES)

Cheong et al. (2022) conducted a systematic review and meta-analysis to investigate the relationship between obstructive sleep apnea (OSA) and FES. The systematic review included 12 studies, nine of which were included in the meta-analysis, with a total of 1,109 individuals. The analysis of the data determined a significant association between OSA and FES (OR = 1.89, 95% CI = 1.27-2.83, I 2 = 44%). Upon further investigation the study determined the more severe the OSA was, the higher the risk of developing FES. Patients with severe OSA had the highest risk of developing FES (OR = 3.06, 95% CI = 1.62-5.78, I 2 = 0%), followed by moderate OSA (OR = 2.53, 95% CI = 1.29-4.97, I 2 = 0%), and patients with mild OSA had the lowest risk (OR = 1.76, 95% CI = 0.85-3.62, I 2 = 0%). The authors concluded their was a positive association between OSA and FES with increasing severity of OSA correlating with significantly higher risk of FES. Limitations in the study were important covariates such as age, gender and body mass index were not adjusted. The authors recommend more longitudinal studies with sufficient duration of follow-up to better characterize the relationship between OSA and FES.

Acar et al. (2021) conducted a randomized controlled trial (RCT) of 51 patients with obstructive sleep apnea hypopnea syndrome (OSAHS) to assess the long-term effects of positive airway pressure (PAP) therapy on the eyelid and the ocular surface. Over a period of 18 months patients were treated with PAP then the scores were compared for the pre- and post-PAP values for eye examination which included the presence of FES, ocular surface disease index (OSDI) questionnaire results, Schirmer I test, tear film breakup time (TBUT), and corneal staining. The presence of FES before and after PAP was 56.9% and 74.5% (p < 0.01). FES stage was determined as 1.41 \pm 0.98 before PAP and 0.78 \pm 0.78 after PAP (p < 0.01). Pre-PAP and post-PAP ocular surface disease index OSDI results were 47.79 ± 21.04 and 42.17 ± 19.97 , (p < 0.01). Schirmer values before and after PAP were 7.23 \pm 1.95 and 8.49 \pm 1.79 mm, (p < 0.01). TBUT values before and after PAP were 7.11 \pm 1.82 and 8.68 \pm 1.76 seconds, (p < 0.01). Scores of the corneal staining stages before and after PAP were 1.05 \pm 0.75 and 0.68 \pm 0.54, (p < 0.01). The authors concluded OSAHS was associated with low Schirmer and TBUT values, high scores on the OSDI questionnaire, and high corneal staining. Normal sleep patterns returned after appropriate use of PAP along with relief of systemic findings and ocular surface problems. The authors believe long term use of PAP (at least one year) improves FES and overcomes the problem of ocular irritation that occurs in the early stage of PAP therapy. Limitations of the study include lack of blinding when performing the ocular screenings and small sample size.

De Gregorio et al. (2021) published an article reviewing the demographics, pathogenesis and treatment of FES. FES is a frequent and under-diagnosed eyelid disorder syndrome characterized by eyelid laxity that determines a spontaneous eyelid eversion during sleep associated with chronic papillary conjunctivitis and systemic diseases. Many types of

involutional, local and systemic diseases can cause eyelid laxity. FES is characterized by upper eyelids that easily distort and turn out with minimal lateral traction and the tarsus appears soft, rubbery and easily folded. Patients present with marked papillary conjunctivitis underneath the eyelids with symptoms of ocular discomfort. The patients usually complain of tearing, redness, irritation such as photosensitivity, foreign body sensation, pain, mucoid discharge, dryness, eyelid swelling and blurred vision. Corneal punctate erosions, keratitis, and abrasions are often reasons for ophthalmological examine. In addition, clinical features may include dermatochalasis, trichiasis, entropion, ectropion, eyelid and lash ptosis, meibomian gland dysfunction and recurrent chalazia. Patients with FES are often obese with a BMI > 30kg/m, and frequently affected by OSAHS. FES has been reported as the most frequent ocular disorder associated with OSAHS. FES is treated with topical medication for related ocular surface diseases, medical therapy, and/or with surgical approach. If medical management of FES fails, surgical approach may be indicated for both symptomatic relief and preservation of ocular surface integrity. Various surgical techniques have been proposed for the correction of the superior eyelid laxity, focusing on the resolution of the upper eyelid spontaneous eversion. The authors concluded due to these clinical features FES occurs more frequently than expected because it is often under-diagnosed and misdiagnosed. Due to frequent association with OSAHS, FES early recognition is important to avoid serious sightthreatening and life-threatening conditions.

Lagophthalmos

Proper eyelid closure and a normal blink reflex are essential to maintaining a stable tear film and a healthy corneal surface. Patients affected with lagophthalmos are unable to fully close their eyelids, and they may describe symptoms of dry and irritated eyes. Common morbidities of lagophthalmos are corneal exposure and subsequent keratopathy, which may progress to corneal ulceration and infectious keratitis. It is important to recognize lagophthalmos early in the patient's course and begin treatment as soon as possible. The choice of therapy requires an understanding of both the etiology and expected duration of the lagophthalmos. (AAO 2008)).

Upper Eyelid Retraction

Upper eyelid retraction is defined by abnormally high resting position of the upper lid. This produces visible sclera between the eyelid margin and corneal limbus, which produces the appearance of a stare with an accompanying illusion of exophthalmos. Eyelid retraction can lead to lagophthalmos and exposure keratitis, which can cause mild ocular surface irritation to vision-threatening corneal decompensation. The most common causes of upper eyelid retraction include thyroid eye disease, recession of superior rectus muscle, and contralateral ptosis. (AAO 2021).

Hoang T et al (2021) completed the 2022 update on clinical management of <u>Graves Graves'</u> disease and thyroid eye disease (TED). General treatment of patients with TED includes reversal of hyperthyroidism, monitoring for and prompt treatment of hypothyroidism, and cessation of smoking, if applicable. First-line therapy for individuals with moderate to severe TED would include intravenous glucocorticoids. Surgery for TED is typically performed either emergently, such as for optic neuropathy, globe subluxation, or corneal thinning/perforation due to exposure keratopathy, or for rehabilitation after the disease has run its active course. Eyelid changes due to TED are common and include upper and lower eyelid retraction and eyelid fat compartment expansion. Eyelid retraction surgery is aimed at lowering the upper eyelid and raising the lower eyelid to correct the "thyroid stare" appearance. Eyelid contouring is targeted to restore the natural height and contour of the eyelid, including decreasing the fat compartment expansion and minimizing the temporal flare, which occur as part of the disease state. Eyelid surgery

Brow Ptosis and Eyelid Repair (for Louisiana Only) UnitedHealthcare Community Plan Medical Policy Proprietary Information of UnitedHealthcare. Copyright 2023 United HealthCare Services, Inc. Page 7 of 12 Effective TBD

is typically the last step in the rehabilitation of the patient's appearance. The total time between onset of TED to the final eyelid surgery can span several years.

Velasco Cruz et al (2013) published an article addressing graves upper eyelid retraction. Graves upper eyelid retraction (GUER) is the most common and characteristic sign of Graves orbitopathy. In early case series lid retraction was found in 94.0% of the patients. Population-based studies have yielded similar results. Retraction implies that the resting position of the affected lid is abnormally high. The lid position is usually measured with a millimeter ruler as a linear distance between the pupil center and the edge of the lid margin at the twelve o'clock position. The authors described in historical sequence the evolution of surgical attempts beginning in 1934. In summary, the plethora of technical variations described for the correction of GUER strongly suggests that the results are variable with any type of surgery. The upper lid retractors (LPS and Müller muscle) can be debilitated separately or in combination by an anterior or posterior approach. The muscles can be recessed, partially resected, or lengthened. Various materials have been tried as spacers between the recessed retractors and the upper tarsal border, but the results were not better than those obtained by just weakening the retractors. Residual lateral retraction is a well-known phenomenon, and most surgeons do more aggressive surgery laterally.

Dickinson J et al (2009) published an article describing thyroid-associated orbitopathy (TAO): who and how to treat. In this article she mentions that steroids remain the most useful medical treatment for active TAO. The principal limitations of steroids are the frequent Cushingoid side effects, and the tendency of the disease to relapse when they are withdrawn. Surgical rehabilitation can safely commence about 6 months after all symptoms and signs have stabilized, but there is no clinical detriment to waiting longer. Surgery must follow a strict sequence determined by potential side effects of each step. Thus, orbital decompression precedes strabismus surgery, which precedes eyelid surgery, first to lengthen and finally to debulk the eyelids/brows and remove excess skin. Eyelid lengthening frequently improves exposure symptoms. Upper eyelids can be lengthened via an anterior or posterior approach and are best done under local anesthetic to allow intraoperative adjustment. There are numerous techniques for upper lid lengthening, most showing success rates of 77% to 100%. In summary, the available treatments are far from perfect, but appropriate selection of treatments to the individual and timely intervention can lead to very satisfactory outcomes, with restoration of visual function, appearance, and improved quality of life.

Medial and Lateral Canthoplasty/Canthopexy

Clinical Practice Guidelines

American Academy of Ophthalmology (AAO)

The AAO clinical coverage guidelines include the following indications for a reconstructive lateral or medial canthoplasty:

- Lid Malposition due to horizontal laxity
 - o Involutional ectropion
 - Poor lid-to-globe apposition causing exposure keratopathy
 - Punctal ectropion causing epiphora
 - o Involutional entropion
 - Significant ocular discomfort caused by lashes and keratinized skin rubbing directly on cornea
 - Pathophysiology
 - Lower-lid laxity
 - Dehiscence of lower lid retractors

Brow Ptosis and Eyelid Repair (for Louisiana Only) UnitedHealthcare Community Plan Medical Policy Proprietary Information of UnitedHealthcare. Copyright 2023 United HealthCare Services, Inc.

- Overriding orbicularis often exacerbated by irritative symptoms causing blepharospasm ("spastic" entropion)
 Enophthalmos
- Lower-lid retraction
 - o Involutional lid laxity
 - Cicatricial infection, inflammation, trauma, burns, postsurgical (e.g., lower-lid blepharoplasty, laser skin resurfacing)
 - o Mechanical midface ptosis, craniofacial anomalies, tumor
 - o Paralytic facial nerve palsy
- Tear pump failure Involutional and/or paralytic
- Medial canthal tendon (MCT) laxity
 - Severe laxity, especially in setting of facial nerve paralysis, can cause punctal ectropion, medial lower lid retraction, lagophthalmos/exposure keratopathy, and epiphora.
 - o Performing lateral canthal tendon (LCT) tightening in presence of MCT laxity can lateralize punctum and cause lacrimal outflow deficiency.
- Canthal malposition
- o Involutional, developmental, postsurgical, or traumatic
- Floppy eyelid syndrome
 - Marked lid laxity associated with softening of tarsus
 - Multiple possible factors implicated in pathogenesis:
 - Prone or side sleeping position causes mechanical pressure on lids
 - Ischemia and reperfusion injury
 - Upregulation of matrix metalloproteinases (MMP) implicated in elastin degeneration
 - o Lids can spontaneously evert during sleep, causing exposure keratopathy and chronic papillary conjunctivitis
 - o Associated with obstructive sleep apnea and obesity
 - o Surgical treatment involves upper-eyelid tightening
- Eyelid imbrication
 - o Lid laxity causes upper-lid margin to overlap lower lid
 - Upper palpebral conjunctiva rubs across lower lashes, leading to chronic irritation
 - o Sometimes associated with floppy eyelid syndrome
 - o Can be addressed with lower- and/or upper-lid tightening
- Reconstruction following trauma or surgery
 - o Traumatic LCT/MCT avulsion
 - Must rule out canalicular injury with MCT avulsion
 - o LCT resuspension following emergent lateral canthotomy and cantholysis for orbital compartment syndrome
 - o Tumor resection

U.S. Food and Drug Administration (FDA)

This section is to be used for informational purposes only. FDA approval alone is not a basis for coverage.

Brow ptosis repair and eyelid repair are procedures and, therefore, not regulated by the FDA. However, devices and instruments used during the surgery may require FDA approval. **Refer to** See the following website for additional information: http://www.accessdata.fda.gov/scripts/cdrh/cfdocs/cfPMN/pmn.cfm.https://www.accessdata.fd

a.gov/scripts/cdrh/cfdocs/cfPMN/pmn.cfm (Accessed December 22, 2022) February 3, 2021).

References

Acar M, Firat H, Yuceege M, et al. Long-term effects of PAP on ocular surface in obstructive sleep apnea syndrome. Can J Ophthalmol. 2014 Apr;49(2):217-21.

American Academy of Ophthalmology, Lateral and <u>mMedial cMedial C</u>anthoplasty, Oculofacial Plastic Surgery Education Center.

Burkat CN, Lemke BN. Acquired lax eyelid syndrome: an unrecognized cause of the chronically irritated eye. Ophthal Plast Reconstr Surg. 2005 Jan;21(1):52-8.

Chambe J, Laib S, Hubbard J, et al. Floppy eyelid syndrome is associated with obstructive sleep apnoea: a prospective study on 127 patients. J Sleep Res. 2012 Jun;21(3):308-15.

Cheong AJY, Ho OTW, Wang SKX, et al. Association between obstructive sleep apnea and floppy eyelid syndrome): Asystematic review and meta-analysis. Surv Ophthalmol. 2022 Nov 22:S0039-6257(22)00170-9.

De Gregorio A, Cerini A, Scala A, et al. Floppy eyelid, an under-diagnosed syndrome: a review of demographics, pathogenesis, and treatment. Ther Adv Ophthalmol. 2021 Dec 5;13:25158414211059247.

Dickinson J, Perros P. Thyroid-<u>aAssociated oOrbitopathy: wAssociated Orbitopathy: W</u>ho and hHow to tTreat. Endocrinology and Metabolism Clinics, 2009-06-01, Volume 38, Issue 2, Pages 373-388.

Fowler AM, Dutton JJ. Floppy eyelid syndrome as a subset of lax eyelid conditions: relationships and clinical relevance (an ASOPRS thesis). Ophthal Plast Reconstr Surg. 2010 May-Jun;26(3):195-204.

Hoang TD, Stocker DJ, Chou EL et al. 2022 Update on <u>celinical melinical Management</u> of <u>geraves decraves'</u> Disease and <u>trhyroid eEye</u> <u>d</u>Thyroid Eye</u> Disease. Endocrinology and Metabolism Clinics. N Am 51 (2022) 1-18.

Velasco Cruz AA, Tibeiro SFT, Garcia DM, et al. Graves Upper Eyelid Retraction. Survey of Ophthalmology, 2013-01-01, Volume 58, Issue 1, Pages 63-76.

Korn BS, et al. Video Atlas of <u>o</u><u>culofacial p</u><u>Oculofacial P</u>lastic and <u>r</u><u>R</u><u>econstructive</u> <u>s</u><u>Reconstructive</u> Surgery. 2nd ed. Elsevier Inc. 2016. Chapter 21, Internal Brow Plasty; p.143-146.

Nerad JA. Techniques in ophthalmic plastic surgery. 2nd ed. Philadelphia: Elsevier; 2021.

Periman LM, Sires BS. Floppy eyelid syndrome: a modified surgical technique. Ophthal Plast Reconstr Surg. 2002 Sep;18(5):370-2.

Valenzuela AA, Sullivan TJ. Medial upper eyelid shortening to correct medial eyelid laxity in floppy eyelid syndrome: a new surgical approach. Ophthal Plast Reconstr Surg. 2005 Jul; 21(4):259-63.

<u>Velasco Cruz AA, Tibeiro SFT, Garcia DM, et al. Graves uupper exyelid rRetraction.</u> Survey of Ophthalmology, 2013-01-01, Volume 58, Issue 1, Pages 63-76.

Policy History/Revision Information

| Date | Summary of Changes |
|------|--|
| TBD | Coverage Rationale |
| | • Added language to indicate repair of Floppy Eyelid Syndrome (FES) (CPT |
| | codes 67961 and 67966) is considered reconstructive and medically |

Brow Ptosis and Eyelid Repair (for Louisiana Only) UnitedHealthcare Community Plan Medical Policy Proprietary Information of UnitedHealthcare. Copyright 2023 United HealthCare Services, Inc.

| Data | Summany of Changes |
|------|--|
| Date | Summary of Changes |
| | necessary when all of the following are present and have been documented and confirmed by history and examination: |
| | Subjective symptoms must include eyelids spontaneously "flipping |
| | over" when the member sleeps due to rubbing on the pillow, and one |
| | of the following: |
| | Eye pain or discomfort |
| | Excess tearing |
| | Eye irritation, ocular redness and discharge |
| | Physical examination that documents all of the following: |
| | Both of the following: |
| | - Eyelash ptosis |
| | 1. Significant upper eyelid laxity |
| | One of the following: |
| | Presence of giant papillary conjunctivitis (GPC) |
| | 2. Corneal findings such as one of the following: |
| | Superficial punctate erosions (SPK) |
| | Corneal abrasion (documentation of a history of corneal |
| | abrasion or recurrent erosion syndrome is considered |
| | sufficient) |
| | • Microbial keratitis |
| | • Clear, high-quality, clinical photographs that clearly document FES |
| | and demonstrate both of the following: |
| | Lids must be everted in the photographs |
| | Conjunctival surface (underbelly) of the lids must be clearly |
| | visible |
| | Documentation that conservative treatment has been tried and |
| | failed; examples may include: |
| | Ocular lubricants both drops (daytime) and ointments (bedtime) |
| | Short trial of antihistamines |
| | Topical steroid drops Two shield and/on tening the lide at hedding |
| | Eye shield and/or taping the lids at bedtime Other causes of the eye findings have been ruled out; examples may |
| | Other causes of the eye findings have been ruled out; examples may include: |
| | Allergic conjunctivitis |
| | Atopic keratoconjunctivitis |
| | Blepharitis |
| | Contact lens (CL) complication |
| | Dermatochalasis |
| | Ectropion |
| | GPC that is not related to FES |
| | Ptosis of the lid(s) |
| | Superior limbic keratoconjunctivitis (SLK) |
| | Definitions |
| | Added definition of "Floppy Eyelid Syndrome (FES)" |
| | Applicable Codes |
| | Floppy Eyelid Syndrome |
| | Added CPT codes 67961 and 67966 |
| | Supporting Information |
| | |
| | • Updated Clinical Evidence and References sections to reflect the most |
| | current information |

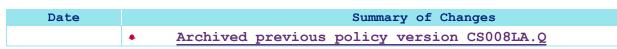

Instructions for Use

This Medical Policy provides assistance in interpreting UnitedHealthcare standard benefit plans. When deciding coverage, the federal, state or contractual requirements for benefit plan coverage must be referenced as the terms of the federal, state or contractual requirements for benefit plan coverage may differ from the standard benefit plan. In the event of a conflict, the federal, state or contractual requirements for benefit plan coverage govern. Before using this policy, please check the federal, state or contractual requirements for benefit plan coverage. UnitedHealthcare reserves the right to modify its Policies and Guidelines as necessary. This Medical Policy is provided for informational purposes. It does not constitute medical advice.

UnitedHealthcare may also use tools developed by third parties, such as the InterQual® criteria, to assist us in administering health benefits. The UnitedHealthcare Medical Policies are intended to be used in connection with the independent professional medical judgment of a qualified health care provider and do not constitute the practice of medicine or medical advice.